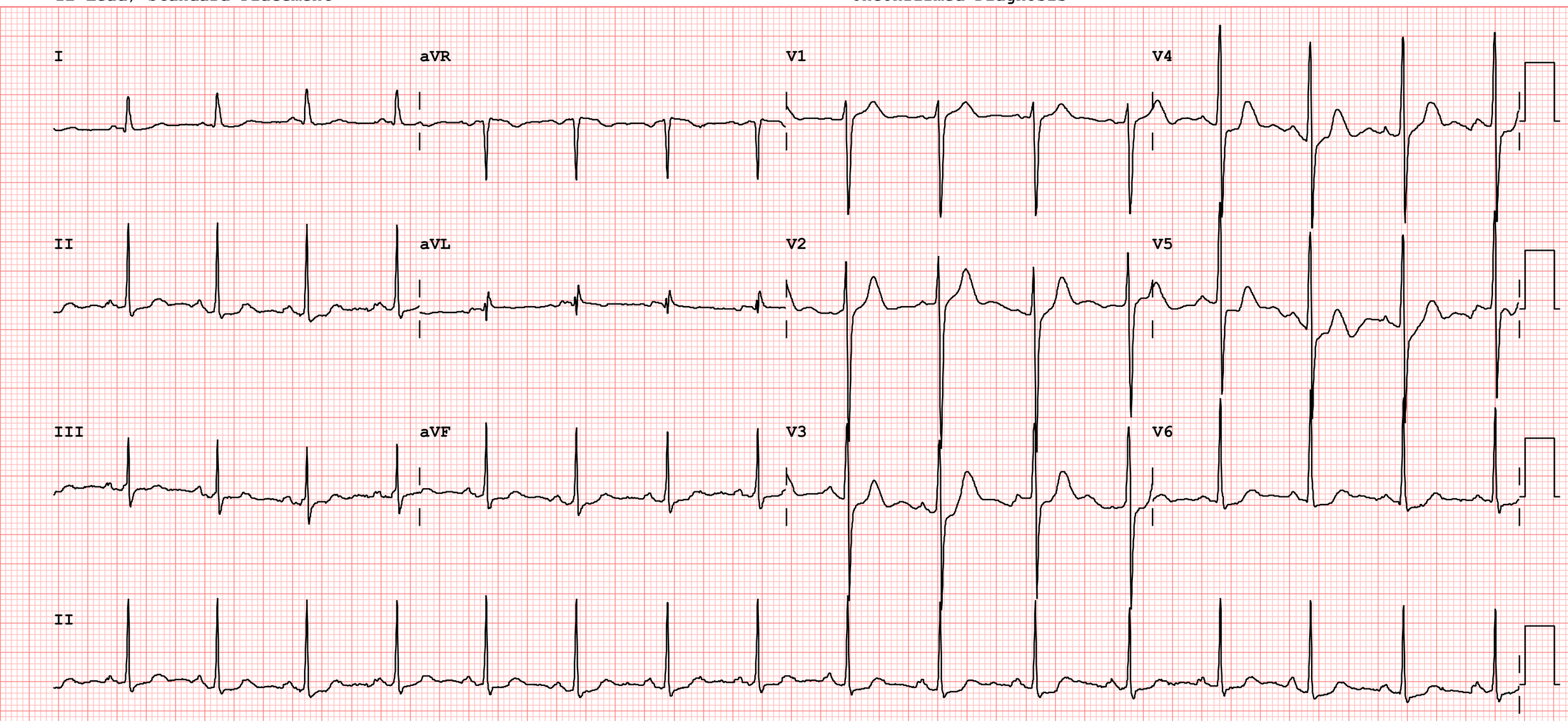
PANJALA PARASHARAMULU 21/09/2020 10:30:49

46 Years Male SRINIVASA HEART CENTRE,HNK,WGL.

Rate	96	. SINUS RHYTHM.....	.....normal P axis, V-rate 50- 99
RR	625	. CONSIDER LEFT VENTRICULAR HYPERTROPHY.....	.....(S V1/V2+R V5/V6) >3.50mV
PR	139		
QRSD	81		
QT	315		
QTcB	398		
QTcF	368		
--AXIS--			
P	21		
QRS	31		
T	51		

- ABNORMAL ECG -

12 Lead; Standard Placement Unconfirmed Diagnosis



Device: Speed: 25 mm/sec Limb: 10 mm/mV Chest: 10.0 mm/mV F 60~ 0.15-150 Hz 100B CL P?